OLGU SUNUMU CASE REPORT

DOI: 10.5336/dermato.2018-61372

# Keratinocytic Epidermal Nevus with Nevus Spilus and Underlying Hemihypertrophy

Hemihipertrofinin Eşlik Ettiği Nevus Spilus ve Keratinositik Epidermal Nevüs Birlikteliği

- Zehra ASİRAN SERDAR<sup>a</sup>,
- Ezgi AKTAŞ KARABAY<sup>a</sup>,
- Nurhan DÖNER<sup>b</sup>

Department of Dermatology,
Bahçeşehir University Faculty of Medicine,
İstanbul, TURKEY
Department of Dermatology,
İzmir Kâtip Çelebi University
Atatürk Training and Research Hospital,
İzmir, TURKEY

Received: 08 May 2018
Received in revised form: 28 Aug 2018
Accepted: 24 Oct 2018
Available online: 01 Oct 2019

Correspondence:
Ezgi AKTAŞ KARABAY
Bahçeşehir University Faculty of Medicine,
Department of Dermatology, İstanbul,
TURKEY/TÜRKİYE
ezgiaktasmd@gmail.com

**ABSTRACT** Epidermal nevi are congenital hamartomas originated from ectodermal cells of embryo. Nevus spilus is an epidermal nevus consisting of a light tan patch with numerous dark brown macules and papules within it. The term 'epidermal nevus syndrome' is used to describe the association of epidermal hamartomas and extra-cutaneous abnormalities. Here we present a rare case of 5 year-old girl with a keratinocytic epidermal nevus and nevus spilus accompanying hemi-hypertrophy which is not consistent with any known epidermal nevus syndromes.

**Keywords:** Epidermal nevus syndrome; hemi-hypertrophy; keratinocytic epidermal nevus; nevus spilus

ÖZET Epidermal nevüsler embriyonun ektodermal hücrelerinden köken alan konjenital hamartomlardır. Nevus spilus, koyu renkli makül ve papüller içeren açık renkli yama tarzında lezyondan oluşan bir epidermal nevüstür. 'Epidermal nevüs sendromu' tanımı epidermal hamartomlar ile ekstra-kutanöz anomalilerin birlikteliğini tanımlamak için kullanılır. Burada nadir görülen, bilinen hiçbir epidermal nevüs sendromu ile uyumlu olmayan bir hemi-hipertrofinin eşlik ettiği keratinositik epidermal nevüs ve nevüs spilusu olan 5-yaşında kız olguyu sunuyoruz.

**Anahtar Kelimeler:** Epidermal nevüs sendromu; hemi-hipertrofi; keratinositik epidermal nevüs; nevüs spilus

eratinocytic nevi and nevus spilus can be associated with epidermal nevus syndromes (ENSs). ENS is defined as epidermal nevus with multisystem involvement such as central nervous system, skeleton, and in some cases, the gastrointestinal tract. Presence of keratinocytic nevus and nevus spilus among with other abnormalities has been reported in some epidermal nevus syndromes. Here a case of 5-year-old girl with keratinocytic epidermal nevus, nevus spilus and hemi-hypertrohpy which is not consistent with any of the reported ENSs, showing a rare coexistence, is presented.

## CASE REPORT

A 5-year-old girl presented with a brown verrucous plaque lesion on her neck which had been present since birth. The parents of the patient also had the complaint of darkening of the color in the patient's right leg. Her mental and motor functions were within the normal limits except the his-

Copyright © 2019 by Türkiye Klinikleri

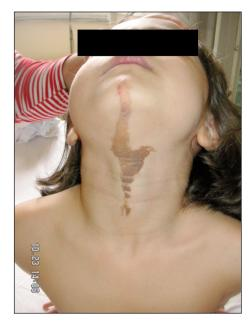

FIGURE 1: Yellow-brown, verrucosus plaque on the neck.

tory of late onset of gait. The patient's parents reported similar lesions in two family relatives of the patient.

Dermatologic examination revealed, yellow-brown, verrucosus plaque in 10cm length and 0.3-2cm width on the neck (Figure 1). A hyper-pigmented patch lesion on the right side of the body that was limited by the midline zone and extented to all over the right leg was present (Figure 2). Numerous black and brown macules and papules of varying sizes were present within the af-

fected area. Hemi-hypertrophy was also noted on the right limb.

The family refused to let us perform biopsies for histopathological examination. Based on the clinical appearence the verrucous lesion on the neck was diagnosed as 'keratinocytic epidermal nevus' and the one along the lower extremity as 'nevus spilus'.

The radiographic examination revealed lengthening and increase in thickness of the bony structures of the hypertrophic side compared with the left side. Physical and neurologic examination showed no neurological, skeletal, or other extracutaneous abnormalities. The common blood count, biochemical tests, calcium and phosphor levels in 24 hour urine sample, abdominal ultrasonograhy, cranial magnetic resonance imaging, electroensephelography were within the normal limits. The patient showed no features related with any ENSs.

Written consent was obtained from the parents of the patient for publication of this case report and any accompanying images.

# DISCUSSION

Epidermal nevi (EN) are hamartomas of keratinocytic or epidermal appendages. Epidermal nevi are congenital hamartomatous leisons derived from epidermal components originating in pluripo-

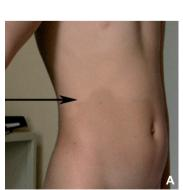

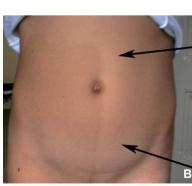

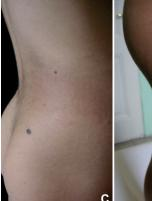



FIGURE 2: A-B) Hyperpigmented patch lesion on the right side of the body, note that it is limited by the midline zone (arrows). C-D) Numerous black and brown macules and papules on the patch lesion.

tential cell mutations during early embriyonic stage. ENSs are defined as the presence of an EN with associated involvement of other organ systems.3 In recent years, data on different ENSs has expanded, and in some of these phenotypes the underlying molecular defects, clinical features and genetic patterns has been elucidated.<sup>4</sup> All ENSs are reported to reflect mosaicism.5 Although most of them, exclusively occur sporadically, there are also hereditary traits. Well known ENSs include Schimmelpenning syndrome, phacomatosis pigmentokeratotica (PPK), nevus comedonicus syndrome, angora hair nevus syndrome, Becker nevus syndrome., Proteus syndrome and Congenital hemidysplasia with ichthyosiform nevus and limb defects (CHILD) syndrome.6

The patient, presented here, had keratinocytic nevus on the neck and nevus spilus on the leg. Nevus spilus (speckled lentiginous nevus) is a variant of congenital melanocytic nevus consisting of a light tan patch with numerous dark brown macules and papules. Recently, macular and papular types of nevus spilus has been described as different histopatological entities and each of them indicates different phacomatosis types. It is considered that macular type of nevus spilus is associated with phacomatosis pigmentovascularis while papular type of nevus spilus accompanies PPK. 8

PPK, one of the ENSs, is characterized by a coexistence of nevus sebaceus that is usually rather large and a papular nevus spilus (speckled lentiginous nevus of the papular type).6 While epidermal nevus presents with Blaschkoid pattern, the melanocytic component usually occurs in checkerboard pattern.4 Central nervous system defects, including mental deficiency, seizures, hemiparesis, and hyperhydrosis, disesthesia, sensory or motor neuropathy are reported to be characteristic neurologic features of the associated papular nevus spilus syndrome.<sup>6,9-12</sup> Additionally, PPK has been reported to be associated with bony asymmetries including hypoplasia of the pelvis, kyphoscoliosis and hemi-atrophy.6 Hemiatrophy of tissue underlying the nevi with muscular weakness appears to be a common finding.<sup>6,11</sup>

The patient had both macular and papular types of nevus spilus and hemi-hypertrophy, suggesting the diagnosis of PPK. However, she didn't have nevus sebaceous, which is the component of the PPK. Instead, the plaque lesion on the patient's neck was consistent with keratinocytic nevus in clinical appearence.

The cooccurence of keratinocytic nevus and nevus spilus is rarely reported. Both the keratinocytic nevus and the nevus spilus the patient had, presented within the blaschkoid pattern, which suggests a common pathogenesis in the development of lesions. Although it is still unclarified, the leisons following Blaschko lines are believed to develop from a genetic mosaicism. The patient showed no extracutaneous anomalies, other than hemi-hypertrophy of the right limb, on that also nevus spilus is present.

Keratinocytic epidermal nevus, nevus spilus and hemihypertrophy cooccurence is not consistent with any of the known ENSs. To the best of our knowledge there is no current data in the English literature reporting the association of keratinocytic epidermal nevus, nevus spilus and hemihypertrophy. It may be hypothesized that during the follow-up new symptoms in the skin or in other systems may develop that may lead the diagnosis of PPK.

Unfortunately as the parents of the patient did not give consent, histopathologic examination could not be performed. Since nevus spilus and epidermal nevus can be diagnosed based on the clinical appearence, we believe that the lack of histopathologic examination may be assumed as a minor limitation. The case is unique with cooccurence of keratinocytic epidermal nevus, nevus spilus and hemihypertrophy which might eventually turn into diagnosis of a epidermal nevus syndrome during the follow-up.

### Source of Finance

During this study, no financial or spiritual support was received neither from any pharmaceutical company that has a direct connection with the research subject, nor from a company that provides or produces medical instruments and materials which may negatively affect the evaluation process of this study.

#### Conflict of Interest

No conflicts of interest between the authors and / or family members of the scientific and medical committee members or members of the potential conflicts of interest, counseling, expertise, working conditions, share holding and similar situations in any firm.

### Authorship Contributions

Idea/Concept: Zehra Aşiran Serdar; Design: Zehra Aşiran Serdar,

Ezgi Aktaş Karabay; Control/Supervision: Zehra Aşiran Serdar, Ezgi Aktaş Karabay, Nurhan Döner; Data Collection and/or Processing: Zehra Aşiran Serdar, Ezgi Aktaş Karabay Analysis and/or Interpretation: Zehra Aşiran Serdar, Ezgi Aktaş Karabay, Nurhan Döner; Literature Review: Ezgi Aktaş Karabay, Nurhan Döner; Writing the Article: Ezgi Aktaş Karabay; Critical Review: Zehra Aşiran Serdar, Ezgi Aktaş Karabay; References and Fundings: Zehra Aşiran Serdar; Materials: Ezgi Aktaş Karabay.

## REFERENCES

- Sugarman JL. Epidermal nevus syndromes. Semin Cutan Med Surg. 2004;23(2):145-57. [Crossref] [PubMed]
- Oyesanya T, Boozalis E, Kwatra SG, Cohen BA. Oesophageal epidermal naevi as a feature of systematised epidermal naevus syndrome. Australas J Dermatol. 2017;59(2): 128-30. [Crossref] [PubMed]
- Asch S, Sugarman JL. Epidermal nevus syndromes: new insights into whorls and swirls. Pediatr Dermatol. 2018;35(1):21-9. [Crossref] [PubMed]
- Happle R. Epidermal nevus syndromes. Semin Dermatol. 1995;14(2):111-21. [Cross-ref]
- Happle R. What is a nevus? A proposed definition of a common medical term. Dermatology. 1995;191(1):1-5. [Crossref] [PubMed]

- Happle R. The group of epidermal nevus syndromes part I. Well defined phenotypes. J Am Acad Dermatol. 2010;63(1):1-22. [Crossref] [PubMed]
- Abrusci V, Benzecry V. Medium-sized nevus spilus of the neck treated with pulsed dye laser. Dermatol Ther. 2017;30(4). [Crossref] [PubMed]
- Vidaurri-de la Cruz H, Happle R. Two distinct types of speckled lentiginous nevi characterized by macular versus papular speckles. Dermatology. 2006;212(1):53-8. [Crossref] [PubMed]
- Vidaurri-de la Cruz H, Tamayo-Sánchez L, Durán-McKinster C, de la Luz Orozco-Covarrubias M, Ruiz-Maldonado R. Epidermal nevus syndromes: clinical findings in 35 patients. Pediatr Dermatol. 2004;2(4):432-9.

#### [Crossref] [PubMed]

- Boente MC, Pizzi de Parra N, Larralde de Luna M, Bonet HB, Santos Muñoz A, Parra V, et al. Phacomatosis pigmentokeratotica: another epidermal nevus syndrome and a distinctive type of twin spotting. Eur J Dermatol. 2000;10(3):190-4.
- Tadini G, Restano L, Gonzáles-Pérez R, Gonzáles-Enseñat A, Vincente-Villa MA, Cambiaghi S, et al. Phacomatosis pigmentokeratotica: report of new cases and futher delieation of the syndrome. Arch Dermatol. 1998;134(3):333-7. [Crossref] [PubMed]
- Boente Mdel C, Asial RA, Happle R. Phacomatosis pigmentokeratotica: a follow-up report documenting additional cutaneous and extracutaneous anomalies. Pediatr Dermatol. 2008;25(1):76-80. [Crossref] [PubMed] [PMC]