Deviated Nasal Septum as a Rare Symptom of Nasopalatine Duct Cysts: Two Case Reports and Review of the Literature

Nazopalatin Kanal Kistlerinin Nadir Semptomu Olarak Nazal Septum Deviasyonu: İki Olgu Sunumu ve Literatür Derlemesi

ABSTRACT A nasopalatine duct cyst develops from the proliferation of epithelial remnants of embryonic nasopalatine ducts present within the incisive canal and it is the most common nonodontogenic cyst in the maxillofacial region. It is usually asymptomatic and has a tendency to occur in males more than females. Nasopalatine duct cysts are one of the most wrongly diagnosed entities owing to location of incisive foramen. In this case report, we presented two rare cases of extensive nasopalatine duct cyst with the symptoms of nasolabial protrusion and nasal septum deviation. Cone beam computed tomography images and treatment of the lesions were presented. Literature review of the nasopalatine duct cysts will also be discussed.

Key Words: Cystic duct; nasal septum; therapy; nonodontogenic cysts

ÖZET Nazopalatin kanal kisti, insiziv kanal içinde bulunan embriyonik nazopalatin kanallarının epitel kalıntılarının proliferasyonu sonucu gelişir ve maksillofasiyal bölgedeki en yaygın nonodontojenik kisttir. Genellikle asemptomatik olup, kadınlardan çok erkeklerde oluşma eğilimi vardır. İnsiziv foramenin konumu dolayısıyla, nazopalatin kanal kisti, en çok yanlış teşhis edilen vakalardan biridir. Bu vaka raporunda, nazolabial protrüzyon ve nazal septum deviasyonuyla birlikte görülen iki nadir, büyük nazopalatin kist olgusu konu edilmiştir. Konik ışınlı bilgisayarlı tomografi görüntüleri ve lezyonların tedavileri sunulmuştur. Nazopalatin kistlerin literatür derlemesi de tartışılacaktır.

Anahtar Kelimeler: Kistik kanal; nazal septum; tedavi; odontojenik olmayan kistler

Turkiye Klinikleri J Dental Sci Cases 2015;1(1):1-6

Response of the patients and typically present as a palatal and/or buccal swelling or a fistula.²⁻⁴

Adnan KILINÇ,^a Nesrin SARUHAN,^a Ümit ERTAŞ,^a Tahsin TEPECİK,^a Betül GÜNDOĞDU,^b Nesrin GÜRSAN^b

Departments of ^aOral and Maxillofacial Surgery, ^bPathology, Atatürk University Faculty of Dentistry, Erzurum

Geliş Tarihi/*Received:* 20.10.2014 Kabul Tarihi/*Accepted:* 27.01.2015

This case report was presented as a poster at Turkish Association of Oral and Maxillofacial Surgery (TAOMS) 20th International Scientific Congress, 19-23 May 2014, Antalya in Turkey.

Yazışma Adresi/Correspondence: Nesrin SARUHAN Ataturk University, Faculty of Dentistry, Department of Oral and Maxillofacial Surgery, Erzurum, TÜRKİYE/TURKEY dt_nesrin@yahoo.com)

doi: 10.5336/dentalcase.2014-42148

Copyright © 2015 by Türkiye Klinikleri

Most of these cysts develop in the midline of anterior maxilla near the incisive foramen. This article reports two cases with clinical presentation, radiographic and pathological findings, treatment and recurrence rates. One feature of these cases is to present large NPDCs with the rare symptom of nasal septum deviation. To our knowledge, only 2 case reports of NPDC associated with nasal septum deviation have been reported in the literature.^{6.7}

CASE REPORTS

CASE 1

A 17-year-old female patient was referred to our hospital complaining of an uncomfortable feeling in the anterior palatal region. The patient mentioned that breathing through the nose was getting more and more difficult during the last couple of months. The patient had no history of a dentoalveolar trauma.

Upon extraoral inspection, a protrusion of the upper lip and the nasal alar bases, which were soft on palpation, were noticeable. There was a slight asymmetry on the upper lip area (Figure 1). The skin color was normal, and no enlarged submandibular, submental, or cervical lymph node was found. There was no sensory disturbance. Intraorally, prominent buccal and palatal swellings were visible, which were painless and resilient on palpation. The overlying mucosa appeared normal in color (Figure 2).

Panoramic radiograph taken showed the extensive round radiolucency with a sclerotic border on the anterior midline maxillary bone. The anterior maxillary teeth were deviated but no distinc-

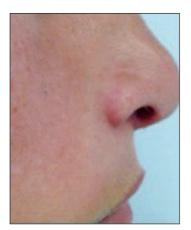

FIGURE 1: Protrusion of the upper lip.

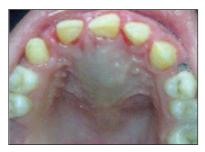

FIGURE 2: Swelling at the anterior palate.

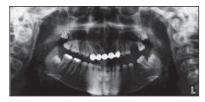

FIGURE 3: Round shaped cyst and displaced roots of the anterior teeth are seen in panoramic radiograph.

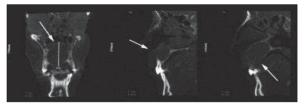

FIGURE 4: Elevated nasal floor on (A), buccal (B) and palatinal bone (C) resorptions on are revealed by CBCT scan images.

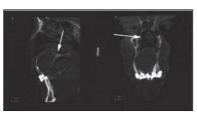

FIGURE 5: Note that the cystic enlargement through the incisive canal (A), and the nasal septum deviation to the left side (B) (Case 1).

tive root resorptions were seen (Figure 3). Teeth in the anterior maxilla were vital, left maxillary incisor had been extracted before and she had a bridge on the anterior maxillary teeth. Reacting positively to the vitality test, this finding led us to turn our attention to the nasopalatine duct cyst.

A cone beam computed tomography (CBCT) scan revealed the large defect which was 33,6 x 31,6 x 28,8 mm in size. The buccal and palatal cortical bone plates both exhibited resorption, and the lesion extended into the nasal cavity (Figure 4). The floor of the nasal fossa was elevated and the nasal septum was deviated (Figure 5).

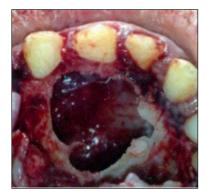

FIGURE 6: Extensive NPDC was enucleated (Case 1).

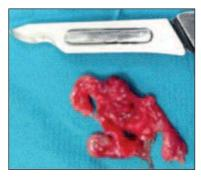

FIGURE 7: The NPDC specimen (Case 1).

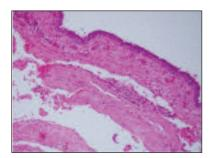

FIGURE 8: Microscopically, cyst lined by ciliated pseudostratified columnar epithelium. Mild chronic inflammation was seen on the cyst wall (Case 1).

Cystectomy was performed after confirming by CBCT. Surgically enucleated lesion adhered to the palatal flap and nasal mucosa (Figures 6, 7). Histologic examination confirmed the diagnosis of NPDC (Figure 8).

CASE 2

In the other case (Case 2), A 55 year-old female patient was referred to our hospital complaining of painless swelling involving anterior palate. The patient gave history that she had not had any systemic diseases or a story of dentoalveolar trauma. Extraoral examination revealed no obvious facial asymmetry and intraorally the patient was examined and it was found out that the patient had a painless swelling and expansion involving anterior palate (Figure 9). Panoramic radiography revealed the round shaped radiolucent lesion just above the apexes of maxillary incisor teeth (Figure 10). The pulp vitality test applied from right canine to left first premolar and teeth were found out as vital. This finding was suggestive of a NPDC.

Cone beam computed tomography images revealed that well defined hypodense lesion, and palatal and nasal floor resorptions (Figure 11, 12). The size of the lesion was 26.0 x 46.8 x 25.8 millimeters. Nasal septum was also deviated but not as much as the case 1. Under local anaestethics, full thickness mucoperiosteal flap was raised palataly

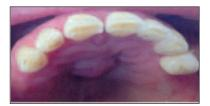

FIGURE 9: Preoperative intraoral image of the Case 2.

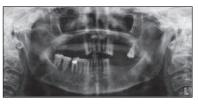

FIGURE 10: NPDC is seen just above the roots of the anterior maxillary incisors on the panoramic radiography (Case 2).

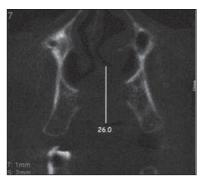

FIGURE 11: Coronal section of CBCT scan shows that radiolucent expansion at the anterior palate and nasal septum deviation to the right side (Case 2).

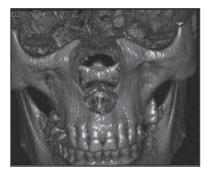

FIGURE 12: 3D reconstructed CBCT image shows the bone resorption (Case 2).

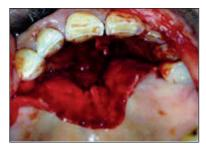

FIGURE 13: Enucleated cyst region (Case 2).

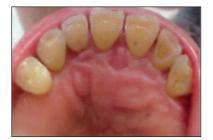

FIGURE 14: Postoperative intraoral image of the Case 2.

and the cyst was enucleated from the bony wall as well as from the palatal mucosa and exposed nasal floor (Figure 13). Postoperatively there was no pain and disturbances (Figure 14).

DISCUSSION

The nasopalatine duct cyst was first ever described by Meyer in 1914.⁸ It develops from the proliferation of epithelial remnants of embryonic nasopalatine ducts present within the incisive canal and it is the most common nonodontogenic cyst in the maxillofacial region with a prevalence of 2.2%.^{5,9-11} It is seen as rounded, hearth-shaped radiolucency at the midline of the anterior maxilla with a sclerotic border. The hearth-shaped radiolucency is due to the anterior nasal spine which is centrally superimposed on the bone defect. In some situations, however, from time to time it can present as unilateral radiolucency and rarely causes root resorption.^{5,9,12} NPDCs can cause divergence of the roots and in our case 1, divergent roots of the maxillary incisors can be seen. Recurrence of NPDC after enucleation has been reported but it is between 0% to %11.^{5,13} About 20% to 30% of cases enucleated have been reported to heal by scar tissue, and have not shown bone regeneration.^{3,14} In our presentation, both cases were enucleated, and no graft or regenerative materials were used.

The diameter of NPDCs varies from 6 mm to mean 17mm, and is likely to be less than 20 mm. A size smaller than 6 millimeters is considered to be a normal anatomic shape of incisive foramen if there are no clinical signs and symptoms.^{3,4,13,15,16} Both of our cases exceeded the sizes of normal anatomic variations.

Most of the NPDC cases are asymptomatic, and they are usually encountered on radiographs of routine dental examinations by chance.^{3,4,9,13} In our cases, both of the patients presented the pathology as palatal and labial swellings. According to the previous case reports, swelling of a palate and/or vestibule is regarded as the most common symptom of the NPDCs.^{3,4} There were no complaints of pain and this finding is compatible with NPDCs general features. If pain is involved, infection may be the cause.^{2,4,5,13} Cortical bone and root resorptions were also reported. In our case 1 and 2, both palatal and buccal cortex were resorbed and floors of the nose were exposed, none of the patients showed root resorptions. There was also slight protrusion of the upper lip and widening of the nasal alar bases in case 1. One interesting sign of both of the cases was the deviation of nasal septum and to our knowledge only 2 cases have been reported in the literature.^{6,7} This sign can be the cause of the difficulty of breathing.

Despite the fact that both of the patients we presented are female, generally NPDCs are seen more frequently in men.²⁻⁵ They have a tendecy to develop between the fourth and sixth decades of life.^{45,9} In our presentation, one of the patients was in her second, and the other one was in her sixth decade of age. The more aggresive form was seen in younger patient but a recent study reported that there was no statistically significant difference in cyst dimensions between the patients older than or equal to 50 years of old and younger than 50 years of old.¹⁷

Accuracy of plain radiographs to exclude the diagnosis of odontogenic lesions adjacent to roots of teeth is troublesome. Superimposition of the non-odontogenic lesions over the apex of teeth have often led to misdiagnoses.^{10,18-25} Therefore NPDCs are one of the most wrongly diagnosed entities owing to location of incisive foramen.^{10,23,24} Since they are radiographically superimposed over the apices of the maxillary central incisors, these radiolucent images complicate the diagnosis and they are wrongly regarded as apical lesions or radicular cysts. Therefore the pulp vitality tests should be performed on the teeth that are radiographically evaluated and supposed to have apical odontogenic lesions. Positive results should direct the dentist's attention to the nonodontogenic entities. If the teeth are endodontically treated, differential diagnosis becomes ambiguous.23,26,27 In such circumstances, conventional radiographs are not capable of distinguishing between odontogenic and non-odontogenic lesions.6,28,29

A cone beam computed tomography scan is worth mentioning at this point. Several studies reported that the CBCT has the ability to show early stages of bony lesions more than periapical and panoramic radiographs.^{28,30} In early stages, odontogenic lesions like apical periodontitis or radicular cyst have their typical features and they are adjacent to the apex of the pathologic teeth. Similarly, if it is the case of an initial stage NPDC, widening of the nasopalatin canal beyond the mean anatomical sizes will be suggestive of an non-odontogenic entities.¹⁰ But the more lesions enlarge, the closer they get to one another's original growing site (NPDC is to the apex of tooth, and radicular cyst is to the incisive foramen). At this situation CBCT scan fails to show actual site of the pathoses. Faitaroni et al. emphasized this point in their case series and stated that CBCT imaging did not provide the information of differential diagnosis between NPDCs and odontogenic lesions like periapical cyst or dental granuloma. But they also reported that CBCT scan is still valuable for plannig the surgery.²³ In our cases, both of the lesions are so extensive that differential diagnosis based on only CBCT imaging, was impossible.

One another way to assess the probable diagnosis of NPDC is magnetic resonance imaging (MRI). It is an non-invasive scanning method and it provides excellent tissue contrast.³¹ In a study comparing the MRI features of different cysts of oral and maxillofacial region. Hisatomi et al., found out that NPDCs have high signal intensity on T1weighted images (T1WI) whereas most cystic lesions in the maxillofacial region have low to intermediate signal intensity on T1WI.^{32,33} According to the authors, it is possible to distinguish NPDCs from radicular cysts and odontogenic keratocysts.³³ But we think that further studies with large numbers of cases are needed to statistically confirm these findings.

Histopathologic features of NPDC is variable and the most common epithelial lining is stratified squamous epithelium. Pseudostratified columnar epithelium, simple columnar or cuboidal epithelium and even ciliated columnar epithelium can also be seen at the same time.³⁴ However, distinguishing NPDCs from radicular cysts can be troublesome especially when the NPDC is composed of only stratified squamous epithelium. Therefore subepithelial stroma should also be evaluated, since NPDCs generally have nerve bundles, muscular walled vessels and lymphatic infiltration in cystic wall. These findings are regarded as characteristic diagnostic feature of NPDCs.¹⁰ In our study, cyst lined by ciliated pseudostratified columnar epithelium. Mild chronic inflammation was seen on the cyst wall.

Consequently, nasopalatine duct cysts are the most common nonodontogenic cyst of the oral cavity seen in the general population. NPDCs must be distinguished from other maxillary anterior radiolucencies. Vitality testing of teeth adjacent to or involved with a cyst-like lesion is mandatory and the final diagnosis could only be performed after histological analysis. It is important that practitioners are aware of the features of the NPDC.

REFERENCES

- Spinelli HM, Isenberg JS, O'Brien M. Nasopalatine duct cysts and the role of magnetic resonance imaging. J Craniofac Surg 1994; 5(1):57-60.
- Vasconcelos R, de Aguiar MF, Castro W, de Araújo VC, Mesquita R. Retrospective analysis of 31 cases of nasopalatine duct cyst. Oral Dis 1999;5(4):325-8.
- Anneroth G, Hall G, Stuge U. Nasopalatine duct cyst. Int J Oral Maxillofac Surg 1986; 15(5):572-80.
- Swanson KS, Kaugars GE, Gunsolley JC. Nasopalatine duct cyst: an analysis of 334 cases. J Oral Maxillofac Surg 1991;49(3):268-71.
- Elliott KA, Franzese CB, Pitman KT. Diagnosis and surgical management of nasopalatine duct cysts. Laryngoscope 2004;114(8):1336-40.
- Dedhia P, Dedhia S, Dhokar A, Desai A. Nasopalatine duct cyst. Case Rep Dent 2013; 2013:869516.
- Cinn YG, Park MK, Kang HJ, Lee HM. A case of endoscopic marsupialization of a nasopalatine duct cyst. J Rhinol 2009;16(2):152-54.
- Meyer AW. A unique supernumerary paranasal sinus directly above the superior incisors. J Anatomy 1914;48:118-29.
- Regezi JA, Sciubba JJ, Jordan RC. Cysts of the jaws and neck. Oral Pathology: Clinical Pathologic Correlations. 6th ed. St. Louis, Mo: Elsevier Health Sciences; 2012. p. 261.
- Suter VG, Büttner M, Altermatt HJ, Reichart PA, Bornstein MM. Expansive nasopalatine duct cysts with nasal involvement mimicking apical lesions of endodontic origin: a report of two cases. J Endod 2011;37(9):1320-6.
- Jones AV, Craig GT, Franklin CD. Range and demographics of odontogenic cysts diagnosed in a UK population over a 30-year period. J Oral Pathol Med 2006;35(8):500-7.
- Escoda Francolí J, Almendros Marqués N, Berini Aytés L, Gay Escoda C. Nasopalatine duct cyst: report of 22 cases and review of the literature. Med Oral Patol Oral Cir Bucal 2008; 13(7):E438-43.

- Bodin I, Isacsson G, Julin P. Cysts of the nasopalatine duct. Int J Oral Maxillofac Surg 1986;15(6):696-706.
- Hedin M, Klämfeldt A, Persson G. Surgical treatment of nasopalatine duct cysts. A follow-up study. Int J Oral Surg 1978;7(5):427-33.
- Righini CA, Boubagra K, Bettega G, Verougstreate G, Reyt E. Kyste du canal nasopalatin: A propos de 4 cas, revye de la literature. Ann Otolaryngol Chir 2004;121:115-19.
- Allard RH, van der Kwast WA, van der Waal I. Nasopalatine duct cyst. Review of the literature and report of 22 cases. Int J Oral Surg 1981;10(6):447-61.
- Suter VG, Sendi P, Reichart PA, Bornstein MM. The nasopalatine duct cyst: an analysis of the relation between clinical symptoms, cyst dimensions, and involvement of neighboring anatomical structures using cone beam computed tomography. J Oral Maxillofac Surg 2011;69(10):2595-603.
- Philipsen HP, Srisuwan T, Reichart PA. Adenomatoid odontogenic tumor mimicking a periapical (radicular) cyst: a case report. Oral Surg Oral Med Oral Pathol Oral Radiol Endod 2002;94(2):246-8.
- Ali M, Baughman RA. Maxillary odontogenic keratocyst: a common and serious clinical misdiagnosis. J Am Dent Assoc 2003;134(7):877-83.
- Faitaroni LA, Bueno MR, De Carvalhosa AA, Bruehmueller Ale KA, Estrela C. Ameloblastoma suggesting large apical periodontitis. J Endod 2008;34(2):216-9.
- de Moraes Ramos-Perez FM, Soares UN, Silva-Sousa YT, da Cruz Perez DE. Ossifying fibroma misdiagnosed as chronic apical periodontitis. J Endod 2010;36(3):546-8.
- Rodrigues CD, Villar-Neto MJ, Sobral AP, Da Silveira MM, Silva LB, Estrela C. Lymphangioma mimicking apical periodontitis. J Endod 2011;37(1):91-6.
- 23. Faitaroni LA, Bueno MR, Carvalhosa AA, Mendonça EF, Estrela C. Differential diagno-

sis of apical periodontitis and nasopalatine duct cyst. J Endod 2011;37(3):403-10.

- Moss HD, Hellstein JW, Johnson JD. Endodontic considerations of the nasopalatine duct region. J Endod 2000;26(2):107-10.
- Tunga U, Bulut E, Kademoğlu O, Hoşgör F. [Nasopalatine duct cyst associated with dens in dente and semi-talon cusp: case report]. Turkiye Klinikleri J Dental Sci 2008;14:31-6.
- Hilfer PB, Bergeron BE, Ozgul ES, Wong DK. Misdiagnosis of a nasopalatine duct cyst: a case report. J Endod 2013;39(9):1185-8.
- Gnanasekhar JD, Walvekar SV, al-Kandari AM, al-Duwairi Y. Misdiagnosis and mismanagement of a nasopalatine duct cyst and its corrective therapy. A case report. Oral Surg Oral Med Oral Pathol Oral Radiol Endod 1995; 80(4):465-70.
- Estrela C, Bueno MR, Leles CR, Azevedo B, Azevedo JR. Accuracy of cone beam computed tomography and panoramic and periapical radiography for detection of apical periodontitis. J Endod 2008;34(3):273-9.
- Bender IB. Factors influencing the radiographic appearance of bony lesions. J Endod 1982;8(4):161-70.
- Lofthag-Hansen S, Huumonen S, Gröndahl K, Gröndahl HG. Limited cone-beam CT and intraoral radiography for the diagnosis of periapical pathology. Oral Surg Oral Med Oral Pathol Oral Radiol Endod 2007;103(1):114-9.
- Lenz M, Greess H, Baum U, Dobritz M, Kersting-Sommerhoff B. Oropharynx, oral cavity, floor of the mouth: CT and MRI. Eur J Radiol 2000;33(3):203-15.
- Hisatomi M, Asaumi J, Konouchi H, Matsuzaki H, Kishi K. MR imaging of nasopalatine duct cysts. Eur J Radiol 2001;39(2):73-6.
- Hisatomi M, Asaumi J, Konouchi H, Shigehara H, Yanagi Y, Kishi K. MR imaging of epithelial cysts of the oral and maxillofacial region. Eur J Radiol 2003;48(2):178-82.
- Neville BW, Damm DD, Allen C, Bouquot J. Oral and maxillofacial pathology. 3rd ed. St. Louis, Mo: Saunders/Elsevier; 2009. p.1-984.