## Extensively Looped Temporary Pacemaker Lead in Pulmonary Artery and Right Heart Chambers: Original Image

Pulmoner Arter ve Sağ Kalp Boşluklarında Aşırı "Loop" Yapmış Geçici "Pacemaker Lead"i

Abdurrahman EKSİK,<sup>a</sup> Mehmet GÜL,<sup>a</sup> Hüseyin Altuğ ÇAKMAK<sup>b</sup>

<sup>a</sup>Clinic of Pediatric Cardiology, Mehmet Akif Ersoy Cardiovascular and Thoracic Surgery Training and Research Hospital, İstanbul <sup>b</sup>Clinic of Cardiology, Rize Kackar Government Hospital, Rize

Geliş Tarihi/*Received:* 06.06.2015 Kabul Tarihi/*Accepted:* 26.11.2015

Yazışma Adresi/Correspondence: Mehmet GÜL Mehmet Akif Ersoy Cardiovascular and Thoracic Surgery Training and Research Hospital, Clinic of Pediatric Cardiology, İstanbul, TÜRKİYE/TURKEY drmq23@gmail.com

**Key Words:** Pacemaker, artificial; complications

**Anahtar Kelimeler:** Kalp pili, yapay; komplikasyonlar

## Turkiye Klinikleri J Cardiovasc Sci 2015;27(3):117-8

doi: 10.5336/cardiosci.2015-46668

Copyright © 2015 by Türkiye Klinikleri

he insertion of a temporary pacemaker can be a lifesaving procedure in the emergency setting. The temporary pacemaker lead was inserted to 64 years old male for syncope attacks due to marked pauses. Procedure was performed in emergency setting without floroscopy. During dual chamber permanent pacemaker implantation, temporary pacemaker lead was found as extensive loop in right heart chamber and pulmonary artery trunk and ended in right atrium (Figure 1). Because of the pacemaker dependence, permanent pacemaker active fixation ventricle lead was implanted from left subclavian vein at first. Afterward, temporary pacemaker lead pulled back and active fixation atrial lead was implanted (Figure 2). If this patient had an atrioventricular complete block, than the temporary pacemaker in the atrium would be ineffective. The sinusoidal arrest provided an effective pacemaker activity from atrium. Temporary pacemaker should be implanted under floroscopy. Especially, if temporary pa-

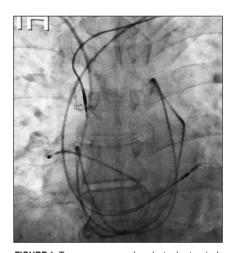

FIGURE 1: Temporary pacemaker electrod extensively looped in pulmonary artery, right ventricle and atrium. Permanent pacemaker ventricle lead was fixed and atrial lead was in superior vena cava (permanent pacemaker leads are shown as arrows).

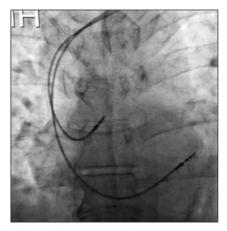

**FIGURE 2:** Permanent active fixation atrial and ventricle leads.

cemaker leads without balloon is advanced without floroscopic examination, there may be a risk of perforation in right heart chamber or pulmonary trunk or branches.<sup>1</sup> Alternatively, echocardi-

ography-guided temporary pacemaker implantation is a well-tolerated option in an emergency setting and in hospitals where fluoroscopy is not available.<sup>2</sup>

## REFERENCES

- Aliyev F, Celiker C, Türkoğlu C, Karadağ B, Yıldız A. Perforations of right heart chambers associated with electrophysiology catheters and temporary transvenous pacing leads. Turk Kardiyol Dern Ars 2011;39(1):16-22.
- Pinneri F, Frea S, Najd K, Panella S, Franco E, Conti V, et al. Echocardiography-guided versus fluoroscopy-guided temporary pacing in the emergency setting: an observational study. J Cardiovasc Med (Hagerstown) 2013;14(3):242-6.