

CASE REPORT

DOI: 10.5336/caserep.2023-100544

Langerhans Cell Histiocytosis Mimicking Seborrheic Dermatitis: The Rare Case in Family Medicine

Ebru UĞRAŞ TİRYAKİ^a, Erhan ŞİMŞEK^b^aGölbaşı Family Health Center No 4, Ankara, Türkiye^bAnkara Yıldırım Beyazıt University Faculty of Medicine, Department of Family Medicine, Ankara, Türkiye

ABSTRACT A 9-month-old baby girl was admitted to our family health center with the complaint of areas of rash concentrated on her skin. A preliminary diagnosis of seborrheic dermatitis was made for the baby, who underwent periodic health examinations, and blood tests were requested. The patient's blood results and general condition were evaluated, and she was referred for further examination. Bone marrow biopsy results showed positive results consistent with Langerhans cell histiocytosis (LCH) on CD1a and langerin staining using immunohistochemistry. When a patient presents with a persistent seborrheic dermatitis-like rash or chronic diaper rash, the healthcare professional should consider the possibility of LCH. Early recognition and accurate diagnosis of LCH are critical for oncological evaluation and treatment. Therefore, it has been concluded that regular health examinations are essential in diagnosing the disease.

Keywords: Skin diseases; dermatitis; doctor-patient relations; consultation

SEBORRHEIC DERMATITIS

Seborrheic dermatitis (SD) is a chronic-recurrent inflammatory skin disease characterized by acanthosis, hyperkeratosis, parakeratosis, focal spongiosis, and accentuated rete ridges. It is known that this disease mainly affects adults.¹ However, it has also been reported that there is a transient infantile form of SD, which can also occur in infants aged 3-4 months.² The incidence in men is much higher compared to women. Its prevalence in adults has been reported to be between 1% and 3%.³ While the cause of the disease is still unknown, many etiologic factors are thought to play a role in the development of the disease.¹

LANGERHANS CELL HISTIOCYTOSIS

Langerhans cell histiocytosis (LCH) is a rare myeloid dendritic cell disease of unknown etiology. It is usu-

ally located in the bones (52%), but the lungs (40%) and skin (7%) may also be affected. While systemic symptoms and organ dysfunction occur in children under two years of age, it usually causes localized bone lesions in older children. In case of orbital involvement, periorbital edema and ptosis may be observed.^{4,5} Diagnosis is made by identifying typical histopathological findings and CD1a-positive cells by biopsy. Bone lesions can be seen as lytic lesions with or without clear borders on plain X-rays.⁶

CASE REPORT

A 9-month-old girl was admitted to the family health center with a complaint of yellow-brown crusting with areas of rash on her skin that did not last for about two months, especially in the diaper area, and dandruff on her scalp (Figure 1).

TO CITE THIS ARTICLE:

Uğraş Tiryaki E, Şimşek E. Langerhans cell histiocytosis mimicking seborrheic dermatitis: The rare case in family medicine. Türkiye Klinikleri J Case Rep. 2024;32(2):29-31.

Correspondence: Ebru UĞRAŞ TİRYAKİ
Gölbaşı Family Health Center, Ankara, Türkiye
E-mail: ebruugras@hotmail.com



Peer review under responsibility of Türkiye Klinikleri Journal of Case Reports.

Received: 29 Nov 2023**Accepted:** 20 Mar 2024**Available online:** 02 Apr 2024

2147-9291 / Copyright © 2024 by Türkiye Klinikleri. This is an open access article under the CC BY-NC-ND license (<http://creativecommons.org/licenses/by-nc-nd/4.0/>).

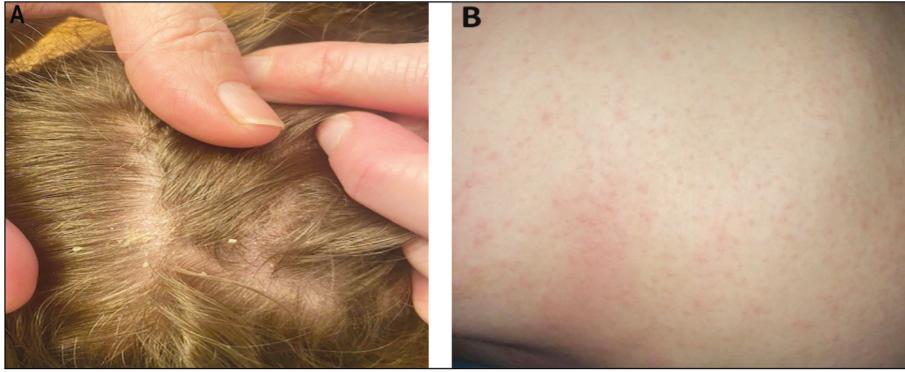

FIGURE 1: It is shown the dandruff on her scalp (A), rash on the abdomen of a 9-month-old baby girl (B).

The baby was born by cesarean section weighing 3,250 g, and no special conditions were observed in the postnatal period. There was no consanguinity between the parents. Blood tests of the baby diagnosed with SD revealed HGB: 7.9 g/dL, HCT: 21%, leukocyte: 15,000/mm³, platelet: 480,000/mm³, and normal liver and kidney values. The ophthalmologist stated that the tear ducts were blocked and massage was required, but during the periodic health examination (PHE), it was understood that this problem continued. On examination, mild exophthalmos was detected in the right eye. The bone marrow biopsy performed on the baby, who was referred for further examination, revealed S-100 and CD1A positivity and diagnosed LCH.

Informed consent for participating in the study was obtained from the parents of the patient included in the study.

DISCUSSION

PHE includes health checks for early diagnosis, physical examination, and health counseling. Research has stated that these checks are essential in the early detection of serious health problems.⁷ Organizations such as United States Preventive Services Task Force, Canadian Task Force on Preventive Health Care and American Academy of Family Physicians, which conduct worldwide studies on PHE, publish guidelines in this field.^{8,9} PHE, which is of critical importance in family medicine, is effective in the early diagnosis of fatty liver, for example, in a 9-month-old baby, and in multi-system diseases, the aim is to prolong life and

reduce treatment complications. An immediate rescue protocol is required for high-risk patients, and alternative medications should be considered and administered for those who do not respond to treatment.¹⁰ LCH, a rare disease usually seen in children between 0 and 3, can affect various systems.^{11,12} LCH may have rashes resembling SD, and as reported by Song et al., LCH can be diagnosed in a 12-month-old baby.^{13,14}

Likewise, our 9-month-old patient was admitted to the family health center complaining of rash areas on her skin that did not last for about two months, especially in the diaper area, and dandruff on her scalp. Timely referral by the family physician is of great importance here. Otherwise, it is seen that wrong diagnosis and, therefore, wrong treatment are inevitable. Therefore, family physicians play a significant role in making the correct diagnosis by guiding possible cases, as in this case. Also, in this case, the initial evaluation, basic laboratory tests for histopathological diagnosis, and biopsy were performed for timely diagnosis of LCH.^{14,15}

This case highlights the importance of periodic medical examinations in diagnosing, treating, and managing LCH, a rare situation in a young child. Thanks to the PHE, it was concluded that the clinician should consider the possibility of LCH when a patient presents with a SD-like rash to avoid delay in diagnosis and treatment.

Source of Finance

During this study, no financial or spiritual support was received neither from any pharmaceutical company that has a direct con-

nection with the research subject, nor from a company that provides or produces medical instruments and materials which may negatively affect the evaluation process of this study.

Conflict of Interest

No conflicts of interest between the authors and / or family members of the scientific and medical committee members or members of the potential conflicts of interest, counseling, expertise, working conditions, share holding and similar situations in any firm.

Authorship Contributions

Idea/Concept: Ebru Uğraş Tiryaki, Erhan Şimşek; **Design:** Ebru Uğraş Tiryaki; **Control/Supervision:** Ebru Uğraş Tiryaki, Erhan Şimşek; **Data Collection and/or Processing:** Ebru Uğraş Tiryaki, Erhan Şimşek; **Analysis and/or Interpretation:** Ebru Uğraş Tiryaki; **Literature Review:** Ebru Uğraş Tiryaki, Erhan Şimşek; **Writing the Article:** Ebru Uğraş Tiryaki, Erhan Şimşek; **Critical Review:** Ebru Uğraş Tiryaki, Erhan Şimşek; **References and Fundings:** Ebru Uğraş Tiryaki, Erhan Şimşek; **Materials:** Ebru Uğraş Tiryaki.

REFERENCES

1. Del Rosso JQ. Adult seborrheic dermatitis: a status report on practical topical management. *J Clin Aesthet Dermatol.* 2011;4(5):32-8. [PubMed] [PMC]
2. Gupta AK, Bluhm R, Cooper EA, Summerbell RC, Batra R. Seborrheic dermatitis. *Dermatol Clin.* 2003;21(3):401-12. [Crossref] [PubMed]
3. Crespo Erchiga V, Ojeda Martos A, Vera Casaño A, Crespo Erchiga A, Sanchez Fajardo F. Malassezia globosa as the causative agent of pityriasis versicolor. *Br J Dermatol.* 2000;143(4):799-803. [Crossref] [PubMed]
4. Ablá O, Egeler RM, Weitzman S. Langerhans cell histiocytosis: current concepts and treatments. *Cancer Treat Rev.* 2010;36(4):354-9. [Crossref] [PubMed]
5. Gadner H, Grois N. Langerhans cell histiocytosis. In: Vouite PA, Kalifa CA, Barrett A, eds. *Cancer in Children: Clinical Management.* 4th ed. Oxford: Oxford University Press; 1998. p.154-69.
6. Kilborn TN, Teh J, Goodman TR. Paediatric manifestations of Langerhans cell histiocytosis: a review of the clinical and radiological findings. *Clin Radiol.* 2003;58(4):269-78. [Crossref] [PubMed]
7. Hunziker S, Schläpfer M, Langewitz W, Kaufmann G, Nüesch R, Battegay E, et al. Open and hidden agendas of "asymptomatic" patients who request check-up exams. *BMC Fam Pract.* 2011;12:22. [Crossref] [PubMed] [PMC]
8. Canadian Task Force on Preventive Health Care [Internet] © 2022 The Canadian Task Force on Preventive Health Care [Cited: 2023 Sep 4] Available from: [Link]
9. United States Preventive Services Task Force [Internet] [Cited: 2023 Sep 4] Recommendation topics. Available from: [Link]
10. Leung AKC, Lam JM, Leong KF. Childhood Langerhans cell histiocytosis: a disease with many faces. *World J Pediatr.* 2019;15(6):536-45. [Crossref] [PubMed]
11. Egeler RM, D'Angio GJ. Langerhans cell histiocytosis. *J Pediatr.* 1995;127(1):1-11. [Crossref] [PubMed]
12. Simko SJ, Garmezly B, Abhyankar H, Lupo PJ, Chakraborty R, Lim KP, et al. Differentiating skin-limited and multisystem Langerhans cell histiocytosis. *J Pediatr.* 2014;165(5):990-6. [Crossref] [PubMed] [PMC]
13. Howarth DM, Gilchrist GS, Mullan BP, Wiseman GA, Edmonson JH, Schomberg PJ. Langerhans cell histiocytosis: diagnosis, natural history, management, and outcome. *Cancer.* 1999;85(10):2278-90. [Crossref] [PubMed]
14. Song H, Song JS, Wallace EB, Kaban LB, Huang MS, Kraft S, et al. A 12-month-old healthy girl with a new oral ulcer and chronic diaper rash. *Dermatopathology (Basel).* 2017;4(1-4):24-30. [Crossref] [PubMed] [PMC]
15. Sholl LM, Hornick JL, Pinkus JL, Pinkus GS, Padera RF. Immunohistochemical analysis of langerin in langerhans cell histiocytosis and pulmonary inflammatory and infectious diseases. *Am J Surg Pathol.* 2007;31(6):947-52. [Crossref] [PubMed]