DOI: 10.5336/caserep.2017-56165

A Huge Pleomorphic Liposarcoma of the Retroperitoneum

ABSTRACT Retroperitoneal liporsarcoma (RLS) is a rare, highly malignant tumor with poor prognosis and high recurrence rate. Pleomorphic liposarcoma is the rarest subtype and is a high grade tumor with cells with very different appearance from normal cells.Herein we report a case of a 68 year-old man with a 35 cm mass adjacent to kidney with synchronous inguinal 7 cm mass. The patient was operated in our clinic and pathology revealed plemorphic liposarcoma. The case was discussed because of its rarity and two mass in the two distinct region.

Keywords: Retroperitoneal liposarcoma; liposarcoma; nephrectomy

oft tissue sarcomas (STS) are rare and locally invasive tumors. The most common type of soft tissue sarcomas is liposarcomas. It consists of <1% of all malignant tumors in adulthood.^{1,2} Retroperitoneal liposarcoma (RLS), is a rare, biologically heterogeneous tumor that presents considerable challenges due to its size and deep location.¹ 85% of RLS are malignant tumors that remain occult for long periods and grow quite large. Their typical symptoms are discomfort, pain or a palpable mass due to large size. These tumors occur most frequently in men, generally in the fifth or sixth decade of life. Magnetic resonance imaging (MRI) provide reliable data about localization of mass and relationship between vascular structures. Although complete surgical resection is mandatory for extending survival, the majority of patients with huge RLS will develop locally recurrent disease following surgery.¹⁻³ So that patients should be followed routinely in every 3 months during first two years.⁴ Pleomorphic liposarcoma is the rarest subtype and is a high grade tumor. The risk of recurrence and metastatis with liposarcoma increases with higher grade. Herein, we report a case of a 68 year-old man with a 35 cm mass adjacent to kidney with synchronous inguinal 7 cm mass.

CASE REPORT

A 68 year-old man, who had been suffering from progressive enlargement and discomfort of abdomen with weight loss during last 3 months.Other past medical and familly histories were unremarkable. On physical examination, a palpable mass on the right flank was found. The abdomen was extremely swollen, tense and dilated veins were apparent over abdomen.

Fatih KURTULUŞ,^a Oğuzhan PARLAKKILIÇ,^b Mustafa Teoman YANMAZ^c

Clinics of ^aUrology, ^cOncology, Kolan International Hospital, ^bNişantaşı University Vocational School, İstanbul

Received: 14.04.2017 Received in revised form: 18.05.2017 Accepted: 22.05.2017 Available online: 15.02.2018

Correspondence: Fatih KURTULUŞ Kolan International Hospital, Clinic of Urology, İstanbul, TURKEY fokurtulus @yahoo.com

Copyright © 2018 by Türkiye Klinikleri

Other examinations were normal. The routine laboratory tests were normal. The computed tomography scan showed a large lobulated, heterogeneous perirenal mass without preservation of perirenal fat (13x18x24.5cm) (Fig ure 1) and an another round solid mass on the right side of bladder (4.4x4.5x4.0 cm) (Figure 1 b). The biopsy of this mass revealed sarcoma. FDG-PET CT scan for staging showed no metastasis. After informed consent was obtained from the patient, retroperitoneal exploration was performed. Large perirenal mass with the introperative impression of renal involvement was present. Ascending colon was adherent to it and displaced anteriorly. Right ureter was pushed across the midline towards left side. Right radical nephrectomy was completed (Figure 2). At the same operative session, the mass on the right

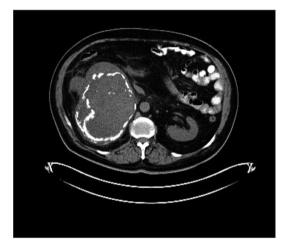

FIGURE 1: a) A Heterogeneous retroperitoneal mass with calcification (13x18x24.5cm) (SUV max 6.5).

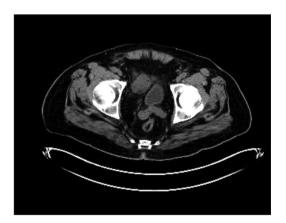

FIGURE 1: b) A mass on right side of the bladder (4.4x4.5x4.0 cm) (SUV max 4.2).

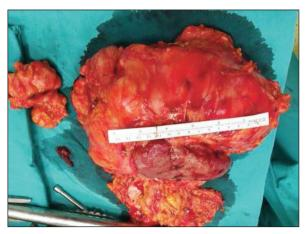

FIGURE 2: Right retroperitoneal mass and synchronous mass on the right side of bladder.

side of bladder was also removed with another incision. The postoperative period was uneventful and the patient was discharged after 3 days. The histopathology was plemorphic liposarcoma with the invasion of renal capsule.

RT was not thought in our patient because of the separated two masses in different locations. Chemotherapy protocol known as AIM (doxorubisin, mesna) schema was started. During the chemotherapy, febrile neutropenia and life-threathening toxicities happened. So, the chemo terapy withhelded. At the nine months follow-up, the patient was asymptomatic without any evidence of recurrence or metastatis.

DISCUSSION

Soft tissue sarcoma account for <1% of all malignant tumors in adults.^{1,2} About 10-15% of adults STS are located in the retroperitoneum (RP). Liposarcoma is the most common variant and accounts for more 50% RP Retrothan or sarcomas. peritoneal liposarcoma is a rare tumor and exhibits considerable histological heterogeneity.¹ The natural behavior of and outcome of STS are dependent of the age of the patient, anatomical site and depth, size, and resectability of the tumor, as well as of histology, grade, nodal disease and distant metastasis.⁶ Most RLS, even of important size, rarely metastasize.1 They occur generally in the 4th and 6th decades of life. The tumors are clinically asymptomatic for a long periods of time, but symptoms can develop when the tumors become large enough. Pain, abdominal mass and weight loss are usually presenting symptoms. Hematuria is rare even when the tumor reaches a large size.⁵ Pleomorphic liposarcoma is the rarest subgroup with higher grade.^{7,8}

The diagnosis and treatment of RLS mandates a multidisciplinary approach. Different imaging studies can be used in the evaluation of retroperitoneal tumors. Ultrasound is useful as a quick first test with limited volue for in-depth evaluation. The diagnostic investigation of choice is contrast-enhanced CT scanning or MRI of the abdomen. Liposarcoma demonstrate a characteristic appearance on CT and MRI with a predominantly fatty component. In most patients with RLS, preoperative radiological findings are nearly diagnostic and pre treatment biopsy therefore unnecessary.¹⁰ In some patients, however, radiology may suggest a different pathology that may not reguire surgery as the first approach as in our case (Lymphoma etc.).

CT scan of the chest and abdomen is choice of investigation for staging. FDG positron emission tomography scan may provide additional biological information about the retroperitoneal tumor and may possibly differentiate a high grade from a low grade tumor apart from staging (detection of metastasis).¹

Surgery is the mainstay of treatment of nonmetastatic retroperitoneal liposarcoma. Total surgical resection with free margins offers good prognosis.⁹ Even after complete resection of RLS, local recurrence remains common and constitutes the most frequent cause of death. Therefore, adjuvant radiation therapy (RT) may constitute a treatment option. Preoperative RT is also regarded as the treatment of choice. It helps to avoid damage to radiation sensitive structures and organs that usually fill in the resection bed.¹¹ RT was not considered as a treatment option in our patient be cause of seperated two masses in different locations. Chemotherapy has an established role in the palliative management of advanced or metastatic soft tissue sarcomas. In a meta-analysis it's shown that adjuvant doxorubicin-based chemotherapy combined with ifosfamide decreases both the local recurrence and the distant metastases significantly in soft tissue sarcomas.¹² Our case was considered as a stage 4 and extensive primary tumor. So that, chemotherapy was thought in our case as considered stage 4 and extensive primary tumor, even though both of the masses were resected completely.

In conclusion, because of the rarity of the disease, patients with suspected retroperitoneal lipsarcomas should be referred to a high-volume center where they can be diagnosed and treated using a multidisciplinary team approach of surgeons, oncologists, radiologists, pathologists.

Informed Consent

Informed consent was obtained from the patient.

Source of Finance

During this study, no financial or spiritual support was received neither from any pharmaceutical company that has a direct connection with the research subject, nor from a company that provides or produces medical instruments and materials which may negatively affect the evaluation process of this study.

Conflict of Interest

No conflicts of interest between the authors and / or family members of the scientific and medical committee members or members of the potential conflicts of interest, counseling, expertise, working conditions, share holding and similar situations in any firm.

Authorship Contributions

Idea/Concept: Fatih Kurtuluş; Design: Oğuzhan Parlakkılıç; Control/Supervision: Fatih Kurtuluş, Mustafa Teoman Yanmaz; Data Collection and/or Processing: Fatih Kurtuluş, Mustafa Teoman Yanmaz; Analysis and/or Interpretation: Fatih Kurtuluş, Oğuzhan Parlakkılıç; Literature Review: Fatih Kurtuluş, Oğuzhan Parlakkılıç; Writing the Article: Fatih Kurtuluş; Critical Review: Mustafa Teoman Yanmaz.

REFERENCES

- Matthyssens LE, Creytens D, Ceelen WP. Retroperitoneal liposarcoma: current insights in diagnosis and treatment. Front Surg 2015;2:4.
- Giray E, Akay EO, Ebiloğlu T, Köprü B, Tahmaz L. [Retroperitoneal liposarcoma: case report]. Bulletin of Urooncology 2015;14:74-6.
- Raza M, Reddy S, Dileep D. Huge retroperitoneal liposarcoma: case report. Paripex-Indian Journal of Research 2014;3(8):125-6.
- Osmanağaoğlu MA, Bozkaya H, Ozeren M, Cobanoğlu U. Primary retroperitoneal liposarcoma. Eur J Obstet Gynecol Reprod Biol 2003;109(2):228-30.

- Kim MJ, Koo HL, Jun SY, Ro JY. Plemorphic liposarcoma of the kidney. A case report. Korean Journal of Pathology 2003;37:210-3.
- Bader DA, Peres LA, Bader SL. Renal liposarcoma. Int Braz J Urol 2004;30(3):214-5.
- Hornick JL, Bosenberg MW, Mentzel T, Mc-Menamin ME, Oliveira AM, Fletcher CD. Pleomorphic liposarcoma: clinicopathologic analysis of 57 cases. Am J Surg Pathol 2004;28(10):1257-67.
- Wang L, Ren W, Zhou X, Sheng W, Wang J. Pleomorphic liposarcoma: a clinicopathological , immunohistochemical and molecular cytogenetic study of 32 additional cases. Pathol Int 2013;63(11):523-31.
- Mayes DC, Fechner RE, Gillenwater JY. Liposarcoma renal. Am J Surg Pathol 1990;14(3):268-73.
- Chew C, Reid R, O'Dwyer PJ. Volue of biopsy in the assessment of a retroperitoneal mass. Surgeon 2006;4(2):79-81.
- Mohindra P, Neuman HB, Kozak KR. The role of radiation in retroperitoneal sarcomas. Curr Treat Options Oncol 2013;14(3):425-41.
- Pervaiz N, Colterjohn N, Farrokhyar F, Tozer R, Figueredo A, Ghert M. A systematic metaanalysis of randomized controlled trials of adjuvant chemotherapy for localized resectable soft-tissue sarcoma. Cancer 2008;113(3):573-81.